# Revision Strategies for Ankle and Hindfoot

Written by Toni Rizzo

This symposium featured 4 presentations covering revision strategies for ankle and hindfoot treatment. The first presentation reviewed evidence for the treatment of ankle osteoarthritis (OA) with supramalleolar osteotomy (SMOT). The second presentation focused on tibiotalocalcaneal (TTC) fusion using the retrograde intramedullary (IM) nail for complex hindfoot problems. Strategies for surgical treatment of hindfoot valgus and varus deformities were described in the third presentation. The final speaker presented case studies of unique hindfoot malalignment with soft tissue concerns, detailing clinical features, diagnosis, and treatment options.

#### SUBSTANTIAL PAIN RELIEF AND FUNCTIONAL IMPROVEMENT WITH SMOT

Alexej Barg, MD, University Hospital of Basel, Basel, Switzerland, discussed the assessment and treatment options for ankle OA. Most patients with deformities of the distal tibia and fibula are younger and have posttraumatic OA. Concomitant problems often include instabilities, muscular dysbalances, and adjacent joint pathologies. Treatments include joint-preserving surgery (JPS) and joint replacement options. The option chosen depends on the complications and stage of ankle OA.

Ankle OA causes an asymmetric joint load and asymmetric cartilage damage. The varus ankle is a complex problem with medialized pull of the heel cord, overload of the medial ankle and lateral ankle ligaments, and overstress of the peroneus brevis tendon. The valgus ankle results in lateralized pull of the heel cord, overload of the lateral ankle and medial ankle ligaments, and overstress of the syndesmotic ligaments.

The primary aims of realignment surgery are osseous and ligamental balancing and restoration of ankle and hindfoot biomechanics. Preoperative assessment includes conventional radiography and single-photon emission computed tomography.

Dr Barg's group treated 42 patients with asymmetric ankle OA: 26 with valgus deformity and 16 with varus deformity [Barg A et al. *Tech Foot Ankle Surg.* 2013]. Anterior ankle arthroscopy was performed in 35 of these patients. Valgus deformities were treated with medial closing wedge osteotomy (OT) (n=26). Varus deformities were treated with medial opening wedge OT (n=11) or lateral closing wedge OT (n=5). At a mean follow-up of 4.8 years, the medial distal tibial angle changed from  $84.6^{\circ} \pm 7.0^{\circ}$  to  $91.2^{\circ} \pm 6.1^{\circ}$  in the varus group and from  $93.5^{\circ} \pm 7.0^{\circ}$  to  $88.8^{\circ} \pm 4.4^{\circ}$  in the valgus group. Visual Analog Scale (VAS) pain scores changed from  $5.2 \pm 2.6$  to  $2.6 \pm 1.8$ . SMOT failed in 4 patients.

Potential complications of ankle JPS can include injury of neurovascular tendons or structures, infection, wound healing problems, delayed union or nonunion, patient noncompliance with rehabilitation, and progression of OA in up to 25% of ankles.

Realignment surgery with SMOT demonstrated substantial pain relief and functional improvement in clinical trials. Complications occurred in up to 25% of patients.

# HIGH SUCCESS RATE WITH TTC FUSION USING THE IM NAIL IN

COMPLEX HINDFOOT PROBLEMS

Complex hindfoot problems that present a challenge for foot and ankle surgeons include Charcot arthropathy, failed total ankle arthroplasty (TAA), ankle and subtalar joint OA, and other deformities. The goal of treatment, regardless of cause, is to realign the foot. Jin Woo Lee, MD, PhD, Yonsei University College of Medicine, Seoul, Korea, discussed implant options for repair of these disorders.

Official Peer-Reviewed Highlights From





Cause	Union Rate, n, (%)	P Value	Union Period, mo	P Value
Charcot arthropathy	11/14 (78)	.598	7.9	.496
Failed total ankle arthroplasty	5/8 (62)		8.4	
Secondary osteoarthritis	10/12 (83)		7.1	
Traumatic	3/3 (100)	.544	4.0	.105
Rheumatoid arthritis	3/3 (100)		10	
Avascular necrosis	1/2 (50)		7	
Polio sequelae	2/2 (100)		2.5	
Septic arthritis	1/2 (50)		17.0	

Table 1. Union Status by Cause

Reproduced with permission from JW Lee, MD.

Implant choices include a cannulated screw, locking plate, external fixator (EF), and retrograde IM nail. Prof Lee prefers TTC fusion with the IM nail because it provides biomechanical stability compared with the EF [Fragomen AT et al. *Foot Ankle Int.* 2008], the lag screws [Berend ME et al. *Foot Ankle Int.* 1997], and the locking plate [O'Neill PJ et al. *Foot Ankle Int.* 2008]. The IM nail allows one-stage correction of deformity [Kane JM et al. *J Bone Joint Surg Br.* 2014] and results in a high union rate [Rammelt S et al. *Foot Ankle Int.* 2013; Mückley T et al. *Foot Ankle Int.* 2011]. Over 4 years, Prof Lee performed TTC fusion with the retrograde IM nail in 34 cases (32 patients). At a mean follow-up of 48 months, the overall union rate was 82% and the union duration was 7.6 months (Table 1).

Improvements in the VAS and American Orthopaedic Foot & Ankle Society scores were statistically significant (P < .05; Figure 1) from preoperation to last follow-up.

Major complications occurred in 23.5% of cases. The failure rate was high in patients with uncontrolled diabetes (71%) vs all others (11%; P=.004).

TTC fusion with the retrograde IM nail offers a chance for successful salvage of complex hindfoot problems. However, there is an increased risk of failure in patients with uncontrolled DM.

## STRATEGIES FOR SURGICAL TREATMENT OF HINDFOOT VALGUS AND VARUS DEFORMITIES

Emilio Wagner, MD, Clinica Alemana, Santiago, Chile, discussed revision strategies for the correction of hindfoot misalignments. Evaluation of hindfoot deformities includes checking for underlying causes, identifying the origin, checking joint status and stiffness, and assessing midfoot compensation. The initial approach to treatment of valgus and varus deformities consists of conservative strategies, including weight and activity modification, orthotics, and physical therapy.

Figure 2 presents an algorithm for surgical treatment of hindfoot valgus deformities.

Figure 3 shows an algorithm for surgical treatment of hindfoot varus deformities.

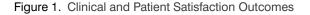

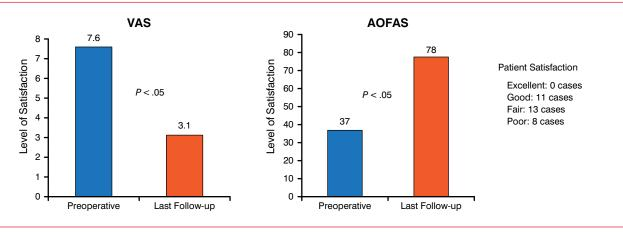

AOFAS, American Orthopaedic Foot & Ankle Society; VAS, Visual Analog Scale. Reproduced with permission from JW Lee, MD.



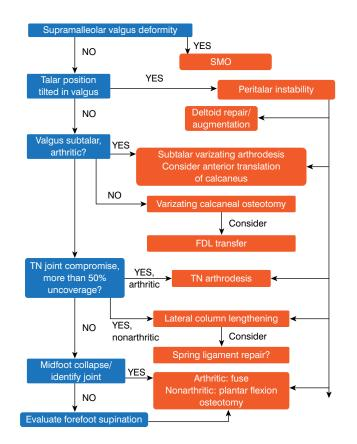

#### Figure 2. Hindfoot Reconstruction for Valgus Deformities

#### Figure 3. Hindfoot Reconstruction for Varus Deformities

Supramalleolar varus deformity

YES NO Talar position YES Deltoid release Tilted in varus osterior tibial tendon lengthening NO Static Phase YES Subtalar joint fixed Add plantar fascia release NO Coleman block test (+): first MTT dorsiflexion Osteotomy in forefoot reconstruction Varus tilt tendency YES PL to PB tenodesis Tendency to invert TN joint subluxated medially If not fully corrected, add: **Dynamic Phase** NO Lateral ligament reconstruction Dorsiflexion power needed YES Achilles tendon lengthening NO PT to middle cuneiform transfer Midfoot and forefoot reconstruction

MTT, manual talar tilt; PB, peroneus brevis; PL, peroneus longus; PT, posterior tibial. Reproduced with permission from E Wagner, MD.

FDL, flexor digitorum longus; SMO, supramalleolar osteotomy; TN, talonavicular. Reproduced with permission from E Wagner, MD.

#### Table 2. Case Studies

Evaluation	Treatment Options		
45-y-old man: cavus foot with hindfoot varus			
Plantar and lateral pain limiting prolonged walking	Nonoperative		
Progressive deformity	Corrective lateral forefoot posting orthotic		
No prior treatment	Physiotherapy		
Sensory loss and dorsiflexion weakness	Accommodative shoe		
Increased calcaneal pitch angle	Annual follow-up or as needed		
Increased medial longitudinal arch	Operative treatment as condition progresses and nonoperative options fail		
Plantar flexed first ray	Calcaneal osteotomy (closing wedge based laterally)		
Claw toes	Plantar fascia release		

(Continued)

#### SELECTED UPDATES ON REVISION STRATEGIES FOR TREATMENT OF ANKLE AND HINDFOOT

#### Table 2. Continued

Evaluation	Treatment Options		
Diagnosis: Charcot-Marie-Tooth disease	Plus or minus tendon transfers		
	Forefoot valgus correction		
55-y-old woman: pe	s planus and hindfoot valgus		
Pain lateral dorsal and deep and midfoot/hindfoot limits walking	Nonoperative: 0ptimized and failed		
Slow, progressive deformity over many years	Operative		
Failed nonoperative treatment	Calcaneal cuboid fusion		
Sensory loss and dorsiflexion weakness	Interposition structural graft to lengthen lateral column		
Tender calcaneal cuboid	Achilles lengthening		
Dorsiflexion causing severe valgus			
Tight Achilles better with knee flexion			
Mild generalized arthritis			
Severe calcaneal cuboid destruction			
Severely shortened lateral column			
27-y-old man: ı	unable to stand or walk		
Leg pain, tender at proximal tibia	Nonoperative: optimized and failed		
Unable to stand or walk	Operative		
Past compound crush trauma	Below knee amputation		
Failed nonoperative treatment for severe rigid deformity	Reconstruction options		
Flaps and skin grafts present	Leg lengthen nail vs frame		
Severe plantar flexion, cavus, hindfoot varus	Revision ORIF nail vs frame		
Approximately 4-cm LLD (some from varus)	Hindfoot and midfoot osteotomies		
Minimal motion rigid	Reconstruction performed		
Tight, rigid Achilles	All of above with frame		
Diagnosis: LLD, tibial nonunion, and rigid equinovarus foot deformity	Surgical steps		
	Intramedullary nail removal		
	Proximal tibial and fibular osteotomy		
	Open reduction and ICBG tibial nonunion		
	Application of 3 frames: tibial lengthening, compression tibial nonunion, and foot equinus and varus deformity frames		

ICBG, iliac crest bone graft; IM, intramedullary; LLD, leg-length discrepancy; ORIF, open reduction internal fixation. Reproduced with permission from M Glazebrook, MD.



For surgical treatment of hindfoot valgus, Prof Wagner recommended taking the alignment to a slight varus. Fusion may be necessary to achieve stability. For hindfoot varus, additional transfers or releases should be considered to regain ankle stability.

## UNIQUE TREATMENT FOR UNIQUE HINDFOOT MALALIGNMENT WITH SOFT TISSUE CONCERNS

Mark Glazebrook, PhD, MD, Queen Elizabeth II Health Sciences Centre, Halifax, Nova Scotia, Canada, reviewed treatment strategies for unique cases of hindfoot malalignment with soft tissue concerns. Hindfoot deformity can be caused by progressive motor sensory conditions such as Charcot-Marie-Tooth disease, nonprogressive disorders such as cerebral palsy and poliomyelitis, and traumatic injuries. Evaluation includes taking a history to determine the source of pain, functional limitations, trauma history, and previous treatments. Physical examination of the standing gait and location of the deformity is important, as is neurologic examination, especially in progressive conditions. Examination also includes assessment of deformity flexibility or rigidity, Achilles length, leg-length discrepancy, and a Coleman block test. Other assessments include diagnostic imaging and electrodiagnostic tests.

According to Prof Glazebrook, a good clinical approach is needed when managing unique cases of hindfoot malalignment with soft tissue concerns; unique cases require unique treatment.

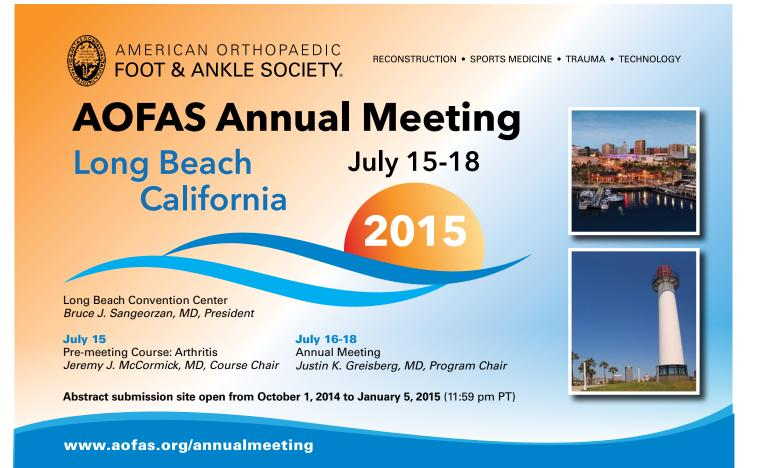

31