

Lumbar Arthrodesis Is a Viable Option for DDD

Written by Mary Beth Nierengarten

Lumbar arthrodesis for the treatment of low back pain from degenerative disc disease (DDD) in patients for whom medical therapy is not successful remains controversial. Previous work has suggested that the outcomes of lumbar fusion for low back pain from DDD are inferior to those in patients with a condition with instability, such as spondylolisthesis. Owoicho Adogwa, MD, Duke University, Durham, North Carolina, USA, presented the results of the Functional Outcomes After Lumbar Spine Fusion Between Patients With Spondylolisthesis and Those With Degenerative Disc Disease study [Moojen W et al. Spine. 2014] that evaluated the 2-year change in patient-reported outcomes after lumbar arthrodesis for DDD and patient-reported outcomes after lumbar arthrodesis between patients with grade 1 spondylolisthesis and DDD.

The nationwide, multicenter study included a total of 1741 patients, 1031 with DDD and 636 with grade 1 spondylolisthesis. Patient demographics were similar in both groups. They were aged an average of 55 years, and the body mass index was about 30 kg/m². A higher proportion of men were diagnosed with DDD than with grade 1 spondylolisthesis (53.70% vs 37.94%, P=.056).

The study included patients aged between 18 and 70 years with low back pain or radiculopathy, and evidence of DDD or grade 1 spondylolisthesis on magnetic resonance imaging. Exclusion criteria were prior back surgery; severe coexisting pathology, including rheumatoid arthritis, osteoarthritis, or metabolic bone disease; and involvement in an active lawsuit for medical or workers' compensation.

Investigators prospectively collected data between January 2003 and December 2010 in a multicenter registry on patient and surgical variables, pain measures, and functional status in patients undergoing lumbar interbody fusion for a primary diagnosis of grade 1 spondylolisthesis or DDD. This is a retrospective analysis of this database.

At the 1- and 2-year follow-up, there were comparable improvements in the visual analog score for back pain and the Oswestry Disability Index scores in the DDD and spondylolisthesis groups (Table 1).

The study also found that significantly more patients with grade 1 spondylolisthesis had a postsurgical pulmonary embolism or deep vein thrombosis compared with patients with DDD (6 vs 0; P=.014), and needed a reoperation (19 vs 8; P=.001). No difference was found between the 2 groups for other complications.

Table 1. Patient-Reported Outcomes at 1 and 2 Years After Surgery

	DDD (n = 636)	Spondylolisthesis (n = 636)	P Value	
One-year follow-up				
BP-VAS	3.50±3.54	3.70±3.80	.490	
LP- VAS	1.68±2.95	4.01±2.76	.004	
ODI	21.30±23.26	21.00±20.84	.728	
Two-year follow-up				
BP-VAS	3.90±2.75	3.2±3.94 .560		
LP- VAS	1.16±3.04	3.98±2.79 .001		
ODI	16.70±21.93	17.10±21.13	.690	

Data presented as mean ± SD.

BP, back pain; DDD, degenerative disc disease; LP, leg pain; ODI, Oswestry Disability Index; VAS, visual analog scale.

Reproduced with permission from O Adogwa, MD.

The authors concluded that in patients with symptomatic DDD, lumbar arthrodesis provided significant improvement in low back pain and functional disability, and thus should be considered a viable option for patients whose back pain has not been treated successful with medical therapy.

Scientific Advisor Note: The patient demographics for the 2 groups were not presented. The higher rate of thromboembolic events in the spondylolisthesis group may be explained by differences in the demographics, such as being older or having more comorbidities, compared with the DDD group. Furthermore, the conclusions by these authors must be balanced against previous results from other studies demonstrating comparable outcomes between operative and nonoperative treatment, and against the fact that this study compared 2 different diagnoses, not 2 different treatments.

MRI and Standing Lateral Radiographs in Diagnosing L4-L5 LDS

Written by Mary Beth Nierengarten

Magnetic resonance imaging (MRI) and standing lateral and flexion-extension (SLFE) radiographs should be obtained in patients thought to have L4-L5 lumbar degenerative spondylolisthesis (LDS). Benjamin D. Kuhns, MS, The Cleveland Clinic, Cleveland, Ohio,



USA, presented the results of a retrospective imaging study [Kuhns BD et al. *Spine J.* 2014] to determine the sensitivity of MRI in diagnosing LDS and whether L4-L5 facet joint effusions predicted LDS.

Mr Kuhns emphasized that detecting LDS can have an impact on decision-making when preparing patients for lumbar surgery. Although the advantages of MRI include the ability to show canal stenosis and facet effusions that have been linked to LDS, Mr Kuhns emphasized that MRI often underestimates the severity of LDS and sometimes misses it altogether.

Mr Kuhns and colleagues retrospectively reviewed 103 patients with LDS. Patients were included in the study if they had a LDS defined radiographically as a slip > 4.5 mm. Mobile LDS was defined as a slip reduction > 3% between SLFE and MRI.

Two independent examiners reviewed other measurements, including the L4-L5 facet effusion diameter on axial MRIs. The kappa coefficient was used to assess the interobserver agreement with >75 demonstrating excellent agreement.

The study found MRI-detected radiographic spondy-lolisthesis in 80 of 103 patients (78% sensitivity) vs 101 of 103 patients (98% sensitivity) with SLFE. The interobserver agreement was \geq 0.8. MRI was associated with a significantly lower slip percentage than SLFE (19.8% vs 22.7%; P < .0001) and a higher anterior height (9.2 mm vs 8.4 mm; P < .0001).

When dividing the cohort of patients into mobile LDS and nonmobile LDS, the data suggest that 48% of the entire cohort had mobile LDS and that mobile LDS had a significantly greater x-ray slip percentage compared with nonmobile LDS (24.4% vs 21.2%; P=.02) and a smaller MRI slip percentage (17.4% vs 22.1%; P=.0007).

In addition, the patients with mobile LDS also had a larger mean effusion width than patients with nonmobile LDS (2.0 mm vs 1.2 mm; P=.0016) and a greater number of effusions > 2 mm (Table 1).

The study also looked at the positive predictive value (PPV) of effusions for mobile LDS and found that the PPV increased from around 50% for a 1 mm effusion to 86% for a 2.5 mm effusion. For effusions > 3.5 mm, the PPV increased to 100% (Figure 1).

Mr Kuhns also highlighted key findings, including the lower sensitivity of MRI compared with SLFE to detect LDS (78% vs 98%) and the PPV of increasing facet effusion width to predict mobile L4-L5 LDS.

Table 1. Results Comparing Mobile LDS With Nonmobile LDS

Mean Measure	Nonmobile LDS	Mobile LDS	P Value
Patients, n	53	50	
Age, y	67	64	.08
X-ray slip, mm	9.5	10.5	.10
X-ray slip, %	21.2	24.4	.02
MRI slip, mm	7.5	5.7	.0002
MRI slip, %	22.1	17.4	.0007
Axial MRI effusion	36	38	.25
Effusion width, mm	1.2	2.0	.0016
Maximum effusion > 2 mm	24	32	.04
Mean effusion > 2 mm	8	25	.0001

LDS, lumbar degenerative spondylolisthesis; MRI, magnetic resonance imaging

Adapted from *The Spine Journal*, Kuhns BD et al, Sensitivity of magnetic resonance imaging in the diagnosis of mobile and nonmobile L4–L5 degenerative spondylolisthesis. Online Ahead of Print, In Press, Corrected Proof. doi: 10.1016/j.spinee.2014.08.006. Accessed 12/8/2014. Copyright (2014), with permission from Elsevier, Inc.

Figure 1. PPV of Effusions for Mobile LDS

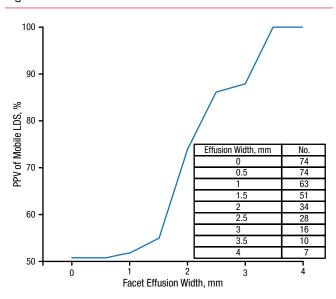

 $LDS, lumbar\ degenerative\ spondylolisthesis; PPV, positive\ predictive\ value.$

Adapted from *The Spine Journal*, Kuhns BD et al, Sensitivity of magnetic resonance imaging in the diagnosis of mobile and nonmobile L4–L5 degenerative spondylolisthesis. Online Ahead of Print, In Press, Corrected Proof. doi: 10.1016/j.spinee.2014.08.006. Accessed 12/8/2014. Copyright (2014), with permission from Elsevier, Inc.



Click to find us on Facebook

facebook.com/mdconferencexpress